

Utility of radioguided surgery in the intraoperative localization of neuroendocrine tumors: Report of 3 cases

Jon A. Uña-Gorospe^{1*}, Sonia Romero-Acevedo², Laura Mora-Martín³

¹Nuclear Medicine Department, Hospital Universitario Nuestra Señora de Candelaria, Santa Cruz de Tenerife. Spain

²Nuclear Medicine Department. Hospital Universitario de Canarias. Carretera Ofra S/N, 38320 La Laguna, Santa Cruz de Tenerife, Spain

³Endocrinology Department. Hospital Universitario Nuestra Señora de Candelaria, Santa Cruz de Tenerife. Spain

ARTICLE INFO

Article type:
Case Series

Article history:
Received: 30 Mar 2025
Revised: 22 Aug 2025
Accepted: 27 Oct 2025

Keywords:
Gamma probe
Tektrotyd
Neuroendocrine
ROLL
GOSTT

ABSTRACT

Neuroendocrine tumors (NETs) represent a heterogeneous group of neoplasms originating from neuroendocrine cells. Overexpression of somatostatin receptors is typically correlated with tumor differentiation.

Localization and characterization of the primary tumor are essential, as radical surgery remains the treatment of choice for resectable disease. Additionally, identifying metastatic disease and assessing its extent are crucial for disease staging and monitoring response aimed at reducing total tumor volume.

Radioguided surgery based on the ability to detect somatostatin receptor overexpression, is a valuable tool that aids in the identification of microscopic and occult endocrine tumors.

In this context, we present three patients who achieved improved outcomes due to enhanced detection and identification of previously indeterminate or undetected lesions on prior imaging or even the detection of tumors that were not easily visualized without radioguided assistance.

Complete tumor removal is a key prognostic factor in patients with NETs, improving quality of life and reducing the risk of tumor recurrence or locoregional metastasis. Achieving R0 or R1 resections has been associated with better survival outcomes.

The successful implementation of radioguided surgery for NETs requires a multidisciplinary approach, both surgeons and nuclear medicine specialists playing a relevant role, and who must be aware of its prognostic significance.

► Please cite this paper as:

Uña-Gorospe JA, Romero-Acevedo S, Mora-Martín L. Utility of radioguided surgery in the intraoperative localization of neuroendocrine tumors: Report of 3 cases. Asia Ocean J Nucl Med Biol. 2026; 14(1): doi:

Introduction

Neuroendocrine tumors (NETs) represent a heterogeneous group of neoplasms that originate from neuroendocrine cells, derived from the ectodermal cells of the neural crest, endocrine glands, islets, and the diffuse neuroendocrine system. They are characterized by producing neuropeptides such as synaptophysin or chromogranin A, and by hormone secretion depending on the organ of origin, leading to great clinical variability.

All NETs are considered potentially malignant, with prognosis influenced by symptoms, site, histological type, and grade of differentiation (mitotic index and Ki-67), and even their metastatic potential varies widely.

Overexpression of somatostatin receptors (SSTR) generally correlates with tumor differentiation, distinguishing well-differentiated NETs (grades G1–G3) from poorly differentiated neuroendocrine carcinomas.

Precise localization of the primary tumor is essential, as radical surgery remains the treatment of choice for resectable disease. Accurate identification of metastatic spread is crucial for disease staging and monitoring tumor volumen reduction therapies, since occult primary NETs increase the risk of dissemination and can lead to high rates of postoperative recurrence.

Radio-guided surgery using different tracers has emerged as a valuable tool for

* Corresponding author: Jon A. Uña-Gorospe. Nuclear Medicine Department. Hospital Universitario Nuestra Señora de Candelaria. Carretera del Rosario 145. 38010. Santa Cruz de Tenerife, Spain. Tel: +0034 92260 2361; Email: junagor@gobiernodecanarias.org

© 2026 mums.ac.ir All rights reserved.

This is an Open Access article distributed under the terms of the Creative Commons Attribution License (<http://creativecommons.org/licenses/by/3.0>), which permits unrestricted use, distribution, and reproduction in any medium, provided the original work is properly cited.

intraoperative localization of NET lesions (1). Several approaches have been described, including sentinel lymph node mapping, radioguided occult lesion localization (ROLL), or Guided intraOperative Scintigraphic Tumor Targeting (GOSTT), each with specific methodological nuances depending on the surgical indication.

Here we present three clinical cases in which radioguided surgery provided clear benefits in the intraoperative management of NETs.

Case 1

A 62-year-old man was incidentally found to have a gastric lesion on CT in 2014. Biopsy confirmed a WHO 2012 G2 NET (Ki-67: 5.2%). The initial ^{111}In -Octreoscan® was negative. The patient underwent endoscopic gastric resection with follow-up until 2021, when $^{99\text{m}}\text{Tc}$ -Tektrotyd® ($^{99\text{m}}\text{Tc}$ -HYNIC TOC) scintigraphy revealed a 1 cm lesion adjacent to the duodenal loop, suggestive of a pathological lymph node.

After a 370 MBq of $^{99\text{m}}\text{Tc}$ -Tektrotyd® injection, radioguided surgery was performed. Intraoperative gamma probe survey identified

an additional focal activity in the duodenal wall, corresponding to a 1 cm nodule beneath the serosa. Mean counts were approximately 60 cps for both nodules, in contrast with background levels of 17–20 cps in the intestine and 50 cps in the liver. Resection beds for both lesions were re-checked with the probe, confirming significant reduction in activity.

Follow-up for G1 NET (T2N1) demonstrated persistent but gradually decreasing levels of CgA and gastrin, without any evidence of recurrence to date.

Case 2

A 77-year-old patient presented with a well-differentiated duodenal NET measuring 15 mm and a 4 cm peripancreatic lymph node metastasis, with elevated chromogranin A levels of 1163 ng/ml. A $^{99\text{m}}\text{Tc}$ -Tektrotyd® scintigraphy with 740 MBq, performed with planar and SPECT-CT acquisition, showed a high SSTR expression consistent with Krenning grade 4 in both lesions, and revealed additional suspicious uptake near the hepatic hilum (Figure 1).

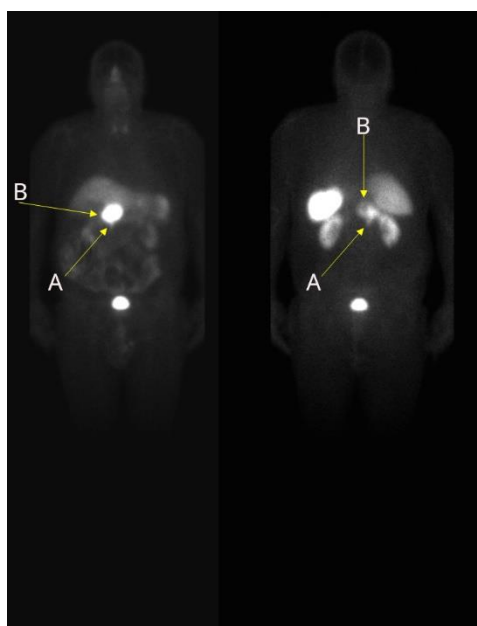

Figure 1. Planar $^{99\text{m}}\text{Tc}$ -Tektrotyd® scintigraphy of Case 2, showing two lesions with high SSTR expression: (A) duodenal primary tumor, (B) peripancreatic lymph node metastasis

Based on these findings, radioguided surgery was then performed after a 400 MBq $^{99\text{m}}\text{Tc}$ -Tektrotyd injection. Intraoperative a gamma probe was used to asses background counts on the normal liver (900 cps) and the digestive tract (800 cps), whereas the primary duodenal lesion, the metastatic node and a retroportal

hiliar node rose to 2000 cps, 4500 cps and 1800 cps, respectively. Notably, the hilar node showed twice the normal liver background uptake, although it had only appeared faintly on SPECT-CT, and was not visible on planar imaging (Figure 2).

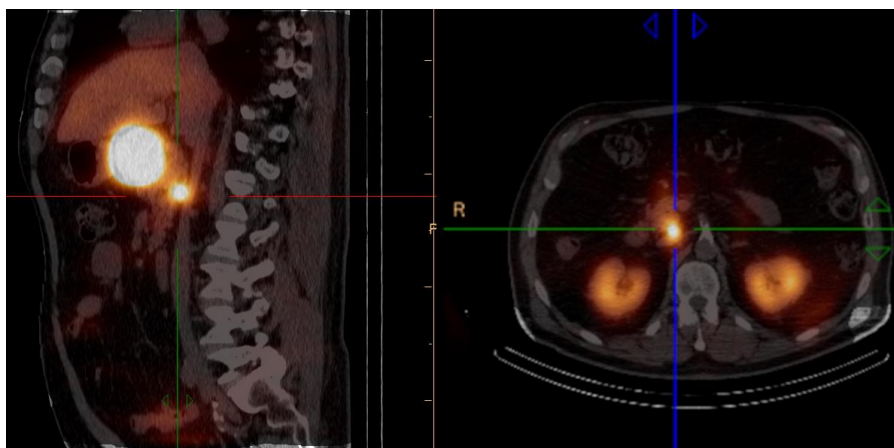

Figure 2. SPECT-CT of Case 2 after 740 MBq ^{99m}Tc -Tektrotyd®. Transaxial and sagittal fused images demonstrate intense uptake in both the enlarged adenopathy and the primary duodenal lesion

Case 3

A male liver transplant recipient developed a focal lesion in the graft, suspicious for NET metastasis, based on positive ^{99m}Tc -Tektrotyd® imaging findings with unknown primary tumor. Serial ^{99m}Tc -Tektrotyd® scintigraphy later revealed a focal radiotracer deposit in the wall of an intestinal loop in the left flank. Radioguided surgery was performed following administration of 370 MBq of ^{99m}Tc -Tektrotyd®,

to identify the intestinal lesion and to investigate possible lymph node foci not detected by the gamma camera or in previous CT.

During surgery, a jejunal lesion was identified, showing high counts of 1325 cps, relative to background intestinal activity of 250 cps. No other foci were found. Pathology results confirmed a well-differentiated NET G2 with R0 resection (Figure 3).

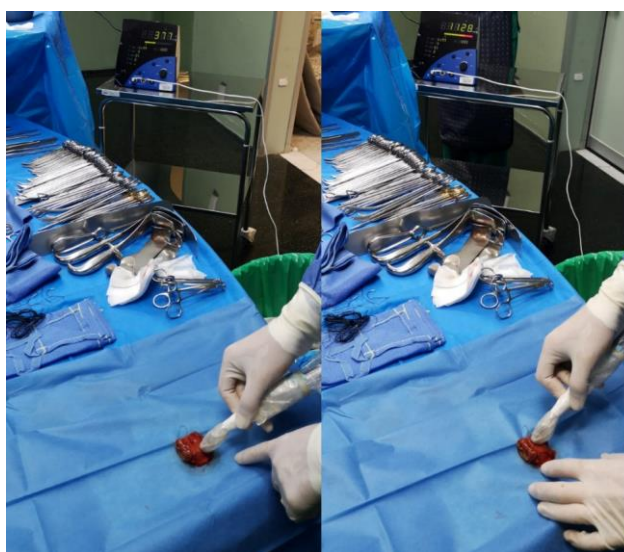

Figure 3. Intraoperative photographs of Case 3 showing gamma probe use during jejunal lesion resection

Discussion

The clinical usefulness of radioguided surgical techniques with radiotracers has been demonstrated for several decades. The first description of a scintigraphic surgical probe dates back to 1981, when Harvey et al. reported its technical and clinical characteristics in bone lesions (2). Since then, gamma probes have evolved and demonstrated their utility at identifying and localizing several lesions, while minimizing

post-surgical side effects, extending their application to parathyroid surgery (3), sentinel lymph node detection in breast cancer (4), and radioguided occult lesion localization (ROLL) (5).

Although less frequently reported, radioguided surgery has also been applied to neuroendocrine tumors (NETs) since the 1990s (6,7) and to tumors derived from the neural crest (8).

At our center, gamma probe-guided procedures are routinely used for sentinel

lymph node mapping for breast, melanoma, and head and neck tumors, as well as to help at parathyroid detection, and occult lesions after intralesional injection of ^{99m}Tc -MAA. More occasional uses include ^{123}I -MIBG in neural crest tumors (8,9) and somatostatin analogues labeled with ^{99m}Tc or ^{68}Ga for NETs (7, 10-12).

Surgical resection remains the most effective curative option for early-stage NETs, and achieving R0 resection is a major prognostic factor, associated with improved survival outcomes and reduced risk of metastasis (13).

Radioguided surgery can contribute to this goal by reducing operative time, minimizing surgical manipulation, and increasing precision. Adams et al. reported that radioguided surgery is among the most sensitive intraoperative tools for detecting microscopic and occult endocrine tumors (14). Our cases illustrate this added value: identifying a duodenal primary missed by conventional imaging, confirming suspicious nodes not clearly visualized in scintigraphy, and localizing a jejunal lesion in a transplant recipient.

$^{68}\text{Ga}/^{18}\text{F}$ -DOTA PET-CT is now considered the gold standard for NET imaging because of its higher sensitivity, superior spatial resolution, and stronger affinity for SSTR compared with SPECT. While PET-CT often detects lesions missed on SPECT, it does not replace the role of intraoperative guidance. PET provides excellent preoperative staging, but lacks real-time applicability during surgery. The gamma probe allows detection and verification of lesions intraoperatively, including subcentimetric or low-uptake foci that may remain indeterminate even on PET. It also helps confirm complete removal of disease, guiding the surgeon toward R0 resection and reducing the need for extensive exploration. Thus, PET-CT and radioguided surgery should be regarded as complementary techniques: PET optimizes preoperative planning, while radioguided surgery enhances intraoperative precision and outcomes.

Radioguided surgery for NETs therefore represents a multidisciplinary approach that relies on close collaboration between nuclear medicine physicians and surgeons. Proper teamwork facilitates accurate localization, reduces surgical time and morbidity, and improves patient outcomes.

Conclusion

Radioguided surgery using ^{99m}Tc -HYNIC-TOC provides a valuable intraoperative tool for localizing neuroendocrine tumors with SSTR overexpression. Although still underreported, our cases illustrate its ability to confirm

indeterminate lesions, detect subcentimetric foci, and support complete resection.

While $^{68}\text{Ga}/^{18}\text{F}$ -DOTA PET-CT remains the gold standard for preoperative NET imaging, radioguided surgery complements it by offering real-time guidance during surgery, reducing surgical time and morbidity, and increasing the likelihood of achieving R0 resection. This approach underscores the importance of close collaboration between nuclear medicine specialists and surgeons in the management of NETs.

Acknowledgement

None.

Conflict of interest

The authors certify that there is no conflict of interest with any financial organization regarding the material discussed in the manuscript.

Ethical consideration

All patients were informed about the procedure and gave their consent.

Contribution of authors

Dr. Uña-Gorospe participated in all radioguided surgeries.

Dr. Romero-Acevedo and Dr. Mora-Martín participated in the surgery for case 3.

All authors contributed to the writing of this article.

References

1. Olmos RV, Vidal-Sicart S, Giammarile F, Zaknun JJ, Van Leeuwen FW, Mariani G. The GOSTT concept and hybrid mixed/virtual/augmented reality environment radioguided surgery. *Quarterly Journal of Nuclear Medicine and Molecular Imaging*. 2014; 58(2): 207-15.
2. Harvey WC, Lancaster JL. Technical and clinical characteristics of a surgical biopsy probe. *Journal of Nuclear Medicine*. 1981; 22(2): 184-6.
3. Ubhi CS, Hardy JG, Pegg CA. Mediastinal parathyroid adenoma: a new method of localization. *Journal of British Surgery*. 1984; 71(11): 859-60.
4. Krag DN, Weaver DL, Alex JC, Fairbank JE. Surgical resection and radiolocalization of the sentinel lymph node in breast cancer using a gamma probe. *Surgical Oncology*. 1993; 2(6): 335-40.
5. Aydogan F, Ozben V, Celik V, Uras C, Tahan

- G, Gazioglu E, et al. Radioguided occult lesion localization (ROLL) for non-palpable breast cancer: a comparison between day-before and same-day protocols. *The Breast*. 2010; 19(3): 226-30.
6. García-Talavera P, Ruano R, Rioja ME, Cordero JM, Razola P, Vidal-Sicart S. Cirugía radioguiada de tumores neuroendocrinos. Revisión de la literatura. *Revista Española de Medicina Nuclear e Imagen Molecular*. 2014; 33(6): 358-65.
7. Hubalewska-Dydejczyk A, Kulig J, Szybinski P, Mikolajczak R, Pach D, Sowa-Staszczak A, et al. Radio-guided surgery with the use of [^{99m}Tc-EDDA/HYNIC] octreotate in intra-operative detection of neuroendocrine tumours of the gastrointestinal tract. *European Journal of Nuclear Medicine and Molecular Imaging*. 2007; 34(10): 1545-55.
8. Uña-Gorospe JA, Muñoz-Iglesias J, De Sequera-Rahola M, Antón L. Usefulness of single photon emission computed tomography (SPECT)/computed tomography and radio-guided surgery in a patient with recurrent pheochromocytoma. *Indian Journal of Nuclear Medicine*. 2013; 28(1): 59-60.
9. Javid M, Callender GG, Baregamian N, Carling T. Pheochromocytomatosis treated by radio-guided surgery. *AACE Clinical Case Reports*. 2017; 3(2): e170-5.
10. El Lakis M, Gianakou A, Nockel P, Wiseman D, Tirosh A, Quezado MA, et al. Radioguided surgery with gallium 68 dotatate for patients with neuroendocrine tumors. *JAMA surgery*. 2019; 154(1): 40-5.
11. Arbizu J, Rodriguez-Fraile M, Dominguez-Prado I, Garrastachu P, Rotellar F, et al. Whole body 18fluoro-l-dopa PET-CT: a useful tool for location and surgical guidance in primary carcinoid tumours. *European Journal of Nuclear Medicine and Molecular Imaging*. 2008; 35(8): 1577.
12. Sadowski SM, Millo C, Neychev V, Aufforth R, Keutgen X, Glanville J, et al. Feasibility of radio-guided surgery with 68gallium-DOTATATE in patients with gastro-entero-pancreatic neuroendocrine tumors. *Annals of Surgical Oncology*. 2015; 22(Suppl 3): 676-82.
13. Morón S, Guevara O, Rosales A, Rojas J. Cirugía radioguiada con análogos de somatostatina radiomarcados en tumores neuroendocrinos: reporte de caso. *Revista Colombiana de Gastroenterología*. 2021; 36(1): 78-84.
14. Adams S, Baum RP, Hertel A, Wenisch HJ. Intraoperative gamma probe detection of neuroendocrine tumors. *The Journal of Nuclear Medicine*. 1998; 39(7): 1155.