# Inguino-scrotal bladder hernia: an unexpected finding on <sup>68</sup>Ga-PSMA-11 PET/CT

Shirin Shahlaei<sup>1</sup>, Sara Shakeri<sup>1</sup>, Fatemeh Farahmandfar<sup>1</sup>, Farshad Emami<sup>2</sup>, Ramin Sadeghi<sup>1\*</sup>

<sup>1</sup> Nuclear Medicine Research Center, Mashhad University of Medical Sciences, Mashhad, Iran
<sup>2</sup> Nuclear Medicine & Molecular Imaging Department, Imam Reza International University, Mashhad, Iran

ARTICLEINFO	ABSTRACT
Article type:	Bladder herniation is an uncommon condition mimicking suspicious metastasis on
Case Report	PET/CT imaging. We report a 67 y/o man with prostate cancer referred for recurrence
Article history: Received: 29Dec 2019 Revised: 17 Mar 2020 Accepted: 4 May 2020	evaluation with <sup>68</sup> Ga-PSMA-11 PET/CT. The scan showed an asymmetric site of intense tracer accumulation in the left inguino-scrotal region with the same SUV <sub>max</sub> to the pelvic bladder. Reviewing cross sectional CT images with PET confirmed the inguino-scrotal bladder herniation.
<i>Keywords:</i> Bladder herniation <sup>68</sup> Ga-PSMA-11	
PET/CT	
Prostate cancer	
Inguino-scrotal	
herniation	

▶ Please cite this paper as:

Shahlaei Sh, Shakeri S, Farahmandfar F, Emami F, Sadeghi R. Inguino-scrotal bladder hernia: an unexpected finding on <sup>68</sup>Ga-PSMA-11 PET/CT. Asia Ocean J Nucl Med Biol. 2020; 8(2):141-144.doi: 10.22038/A0JNMB.2020.45247.1305

# Introduction

Prostate-specific membrane antigen (PSMA) targeted positron emission tomography (PET) is known as a novel imaging tool in prostate cancer with higher sensitivity and specificity than the currently approved PET imaging agents (1). Also, PSMA is expressed in non-prostatic tissues and other pathologic and benign conditions that may cause potential sources for pitfalls while reporting PSMA PET/CT scans. The degree of PSMA uptake is dependent on the extent of PSMA expression and marked PSMA tracer activity is seen in kidneys, ureters, and urinary bladder mostly related to the physiologic tracer excretion way (2). Here we introduce a known case of prostate cancer referred for recurrence evaluation by <sup>68</sup>GaPSMA-11 PET/CT, whereas accidently diagnosed with bladder hernia by reviewing combined PET/CT images, but first simulated nodal recurrence during the first interpretation of PET.

# **Case Report**

A 67 y/o man with history of prostate adenocarcinoma underwent <sup>68</sup>Ga-PSMA-11 PET/CT for recurrence evaluation. The scan was performed 1 hour after IV injection of 3.8 mCi (140.6 MBq) <sup>68</sup>Ga-PSMA-11 on a Biograph 6 truepoint SIEMENS PET/CT scanner from skull top to mid-thigh for 6–8 bed positions at 3 min per position. For transmission scans, whole body CT images were obtained using 4 mm slice thickness

<sup>\*</sup> Corresponding author: Ramin Sadeghi, Nuclear Medicine Research Center, Ghaem Hospital, Mashhad, Iran. Tel: +985138012794; Fax: +985138400494; E-mail: Sadeghir@mums.ac.ir

<sup>© 2020</sup> mums.ac.ir All rights reserved.

This is an Open Access article distributed under the terms of the Creative Commons Attribution License (http://creativecommons.org/licenses/by/3.0), which permits unrestricted use, distribution, and reproduction in any medium, provided the original work is properly cited.

on a spiral six-slice scanner, with 50 mA and 110 Kvp. The iterative method using ordered-subset expectation maximization (OSEM) with two iterations and eight subsets, and 5 mm Gaussian filter size was used for reconstruction of the PET images(3).

For analyzing the scan, PET images were read independently from CT images, and then attenuation-correction combined PET/CT images were reviewed. As a rule, interpreting benign and malignant lesions are primarily on visual analysis and  $SUV_{max}$  values are used as guidance. The results are based primarily on the PET data, and the CT is used for exact anatomic localization (4). The maximum intensity projection (MIP) image demonstrated intense radiotracer activity in the right ischium, as well as an unexpected zone of tracer activity in the left inguino-scrotal region (Figure 1, A, arrow). The fused PET/CT images proved that tracer activity in the right ischium with SUV<sub>max</sub> of 15.4 was in favor of a single bone metastasis in this region. Also, fused sagittal PET/CT slices (Figure 1, B, arrows) showed a teardrop shaped accumulation of radiotracer in the left inguino-scrotal region with SUV<sub>max</sub> of 33.5 which was very similar to the SUV<sub>max</sub> of pelvic bladder (SUV<sub>max</sub>=37), mimicking a suspicious site of metastasis. Reviewing PET images and correlation with concurrent cross-sectional CT slices in axial and coronal sections revealed the nature of activity as a bladder herniation (Figure 1, C and D, arrows).

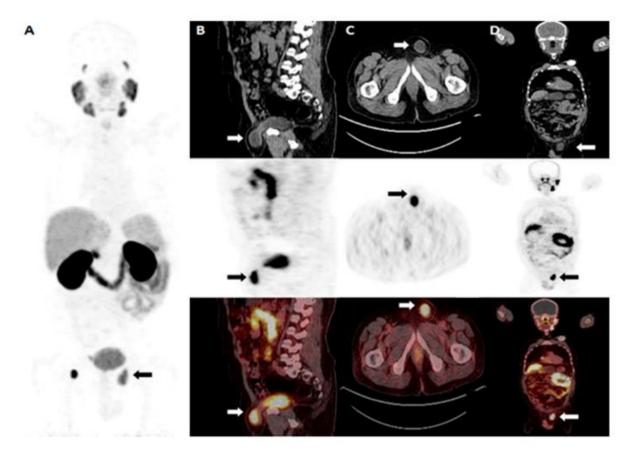

**Figure 1.** Inguino-scrotal bladder herniation in <sup>68</sup>Ga-PSMA PET/CT scan. A: MPI, B, C and D: sagittal, axial and coronal slices of PET/CT, respectively

### Discussion

Bladder herniation is an uncommon clinical presentation comprising up to 4% of all inguinal hernias (4, 5). Most of the patients are asymptomatic and usually detected incidentally on radiographic imaging or at the time of herniorrhaphy (4, 6, 7). In patients with tear-drop (narrow neck) shaped herniated bladder, incomplete emptying of the herniated part can lead to a higher urinary activity in the herniated

bladder which could be a potential source of misinterpretation (8). This clinical pathology rarely showed significant sequel and the most common clinical finding is double or two-phase micturition (7). There are several studies reported inguinal bladder herniation as an important pitfall on 2-[<sup>18</sup>F]-FDG PET/CT (4, 5, 7-13), as well as another report of inguinal herniation of urinary bladder on Na18F PET-CT by Usmani S et al(4).

Extended application of <sup>68</sup>Ga-PSMA-11 PET/CT for prostate cancer imaging encourages us for better cognition of this novel radiotracer. As urinary excretion is the main rout of <sup>68</sup>Ga-PSMA-11 elimination, high physiologic urinary bladder activity at the time point of imaging underestimates the detection of primary involvement or local recurrences by 68Ga-PSMA-11 PET/CT (14). Recent studies have demonstrated the promising role of early dynamic imaging during the first minutes post injection of <sup>68</sup>Ga-PSMA-11 and it was proved that local prostate cancer lesions showed radiotracer activity before the accumulation of radiotracer in the urinary system. Thus, adding early dynamic acquisition to imaging at 60 minutes post injection, may improve detection of PSMA-avid lesions next to the urinary bladder, which may be obscured by physiologic activity of bladder (14, 15). Beside the significance of early imaging, the importance of delayed imaging was noted in different studies. Delayed imaging improves the tumor-to-non tumor ratio in the prostate gland, supporting a role of delayed imaging for better visualization of prostate cancer (16,17).

Here, inguino-scrotal bladder hernia should be considered as a possible cause of inguinal abnormalities on 68Ga-PSMA-11 PET/CT with high SUV<sub>max</sub> similar to the urinary system activity that early dynamic, as well as delayed imaging may help improve the detection rate and decreases the false positive results. Our case report is an example of possible misinterpretation causes in PET images with no relevant combined CT scan. This entity could be a source of false positive diagnosis of nodal metastases in the evaluation of recurrence in malignancies. Careful attention to the nature and intensity of radiotracer accumulation in the suspected area, as well as correlation with CT scan findings avoid these kinds of potential pitfalls on the PET/CT imaging (4, 9, 14).

### Conclusion

Bladder herniation is a possible cause of false positive results in PET images and this case report signifies the concurrent interpretation of the PET images with the corresponding CT data for the correct diagnosis.

### **Conflict of Interest**

The authors declare no conflict of interest.

### References

1 .Czarniecki M, Mena E, Lindenberg L, Cacko M, Harmon S, Radtke JP, et al. keeping up with the prostate-specific membrane antigens (PSMAs): an introduction to a new class of positron emission tomography (PET) imaging agents. Translational andrology and urology. 2018; 7(5):831-43.

2. Shetty D, Patel D, Le K, Bui C, Mansberg R. Pitfalls in Gallium-68 PSMA PET/CT Interpretation-A Pictorial Review. Tomography (Ann Arbor, Mich). 2018; 4(4):182-93.

3. Dadgar H, Emami F, Norouzbeigi N, Vafaee MS, Jafari E, Gholamrezanezhad A, et al. Application of [<sup>68</sup>Ga] PSMA PET/CT in Diagnosis and Management of Prostate Cancer Patients. Molecular Imaging and Biology. 2019:1-8.

4. Usmani S, Marafi F, Ahmed N, Kazem N. Inguinal Herniation of Urinary Bladder on F-18 Sodium Fluoride (NaF) PET-CT. Nucl Med Mol Imaging. 2017; 51(4):368-70.

5. Pirson AS, Krug B, Lacrosse M, Luyx D, Barbeaux A, Borght TV. Bladder hernia simulating metastatic lesion on FDG PET study. Clin Nucl Med. 2004; 29(11):767.

6. Moufid K, Touiti D, Mohamed L. Inguinal bladder hernia: four case analyses. Rev Urol. 2013; 15(1):32-6.

7. Park SH, Kim M-J, Kim JH, Cho AE-H, Park M-S, Kim KW. FDG Uptake in PET by Bladder Hernia Simulating Inguinal Metastasis. Yonsei Med J. 2007; 48(5):886-90.

8. Vadi SK, Mittal BR, Singh H, Kumar R, Dhiman RK. Incidental Detection of Urinary Bladder Herniation in (18) F-Fluorodeoxyglucose Positron Emission Tomography/Computed Tomography Mimicking as Metastatic Deposit in the Inguinal Canal. Indian J Nucl Med. 2019; 34(3):247-8.

9. Puranik AD, Purandare NC, Agrawal A, Shah S, Rangarajan V. Incidentally detected grade 3 cystocele on FDG PET/CT in a case of suspected malignancy. Indian journal of nuclear medicine: IJNM: the official journal of the Society of Nuclear Medicine, India. 2012; 27(4):264-5.

10. Bujan-Lloret C, Garcia-Gomez FJ, de la Riva-Perez PA, Calvo-Moron MC, Castro-Montano J. Incidental diagnosis of bladder herniation by (18)F-FDG PET/CT. Rev Esp Med Nucl Imagen Mol. 2019;38(1):54.

11. Hinojosa D, Joseph UA, Wan DQ, Barron BJ. Inguinal herniation of a bladder diverticulum on PET/CT and associated complications. Clin Imaging. 2008; 32(6):483-6.

12. Kaneta T, Takanami K, Mitamura A, Hiraide T, Fukuda H, Yamada S, et al. FDG accumulation in obturator herniation of the bladder mimicking metastatic disease. Clin Nucl Med. 2009; 34(6):395-7.

13. Wienbeck S, Rahbar K, Birkfellner T, Weckesser M, Juergens KU. Inguino-scrotal herniation of urinary bladder diverticulum in a patient with pancreatic carcinoma: a potential pitfall in whole-body <sup>18</sup>F-FDG PET-CT. Nuklearmedizin. 2008; 47(4):N34-6.

14. Uprimny C, Kroiss AS, Decristoforo C, Fritz J, Warwitz B, Scarpa L, et al. Early dynamic imaging in (68) Ga- PSMA-11 PET/CT allows discrimination of urinary bladder activity and prostate cancer lesions. European journal of nuclear medicine and molecular imaging. 2017; 44(5):765-75.

15. Barakat A, Yacoub B, Homsi ME, Saad Aldine A, El Hajj A, Haidar MB. Role of Early PET/CT Imaging with <sup>68</sup>Ga-PSMA in Staging and Restaging of Prostate Cancer. Scientific reports. 2020; 10(1):2705. 16. Schmuck S, Mamach M, Wilke F, von Klot CA, Henkenberens C, Thackeray JT, et al. Multiple Time-Point <sup>68</sup>Ga-PSMA I&T PET/CT for Characterization of Primary Prostate Cancer: Value of Early Dynamic and Delayed Imaging. Clin Nucl Med. 2017; 42(6):e286-e93.

17. Derlin T, Weiberg D, von Klot C, Wester HJ, Henkenberens C, Ross TL, et al. (68)Ga-PSMA I&T PET/CT for assessment of prostate cancer: evaluation of image quality after forced diuresis and delayed imaging. European radiology. 2016; 26(12):4345-53.